



Kasuistika | Case report

Anomalous left circumflex artery occlusion: A technical challenge in primary percutaneous coronary intervention?

Giuseppe Andò, Vittorio Virga, Olimpia Trio, Alessandro Di Giorgio, Francesco Saporito

Department of Clinical and Experimental Medicine, University of Messina, Italy

ARTICLE INFO

Article history:

Received: 23. 2. 2017

Accepted: 5. 3. 2017

Available online: 31. 3. 2017

Klíčová slova:

Akutní koronární syndrom

Anomálie koronárních tepen

Perkutánní koronární intervence

Keywords:

Acute coronary syndrome

Anomalous coronary artery

Percutaneous coronary intervention

SOUHRN

S anomáliemi koronárních tepen se lze setkat přibližně u 1 % pacientů, u nichž je indikována koronarografie. Většina těchto anomálií se neprojevuje žádnými známkami, symptomy ani komplikacemi a obvykle jsou zjištěny až náhodně během katetrizace. V urgentních situacích mohou pro intervenčního kardiologa anomálie koronárních tepen představovat značný problém, protože je lze obtížně nalézt a následně selektivně kanylovat. Základem úspěšné perkutánní intervence na anomálních koronárních tepnách v urgentních situacích je znalost anatomie a volba vhodných technických prostředků.

© 2017, ČKS. Published by Elsevier Sp. z o.o. All rights reserved.

ABSTRACT

Anomalies of the coronary arteries can be found in approximately 1% of patients undergoing coronary angiography. Most coronary anomalies do not result in signs, symptoms, or complications, and usually are discovered as incidental findings at the time of catheterization. Coronary anomalies may pose several challenges to the interventional cardiologist in the emergency setting, as anomalous vessels may be difficult to find or to selectively cannulate. The knowledge of anatomy and the appropriate selection of suitable technical devices allow achieving successful results in percutaneous intervention of anomalous coronary arteries also in emergency situations.

Introduction

Anomalies of the coronary arteries can be found in approximately 1% of patients undergoing coronary angiography [1,2]. Most coronary anomalies do not result in signs, symptoms, or complications, and usually are discovered as incidental findings at the time of catheterization [3]. However, coronary anomalies may pose several challenges to the interventional cardiologist [4] in the emergency setting, as anomalous vessels may be difficult to find or to selectively cannulate. We present here a case of successful primary percutaneous coronary intervention (pPCI) in a left circumflex artery (LCx) with an anomalous origin.

Case report

A 51-year-old gentleman with familiar history of coronary artery disease, active smoker, presented to the Emergency department of a spoke-hospital with typical chest pain lasting for 1 h. Electrocardiogram (ECG) revealed a minimal ST-segment elevation in the inferior leads. High-sensitivity troponin was markedly elevated, and therefore he was transferred to our hub center for emergency coronary angiography and possible pPCI.

At angiography from the right radial access, the left coronary artery showed only minimal atherosclerotic disease (Fig. 1E). Importantly, only a single branch with obtuse marginal course emerged from the left main beyond the left anterior descending artery. The right coronary artery (RCA) was moderately diseased, but no evidence of plaque rupture or thrombus was evident. Semi-selective injection in RCA with a Judkins Right 3.5 guiding catheter showed the presence of an anomalous vessel, consis-

tent with an anomalous LCx, which was occluded before reaching the left ventricular myocardium and which was considered the culprit lesion. Therefore, this anomalous LCx was selectively engaged with an Amplatz Left 1 guiding catheter (Fig. 1A). The vessel occlusion was crossed with a Sion Blue wire (Asahi) and, after balloon dilatation at the site of occlusion, antegrade flow was restored (Fig. 1B). The anomalous LCx was revealed to supply the postero-lateral left ventricular myocardium – with two obtuse marginal branches – and the basal inferior septum as well – with a small posterior descending artery. The residual lesion on the anomalous LCx was definitively fixed with a 3.0 × 18 mm Xience Alpine drug-eluting stent (Abbott Vascular), using a Balance Middleweight (Abbott Vascular) as a buddy wire (Fig. 1C); finally, low-pressure plain old balloon angioplasty was performed on the bifurcation of the obtuse marginal branches. The final angiographic result was excellent with restoration of Thrombolysis in Myocardial Infarction (TIMI) 3 flow and no significant residual stenosis (Fig. 1D). Despite more than 300 ml of contrast media had been used, laboratory evaluation did not show a worsening in renal function, likely because left ventricular function was preserved (ejection fraction was 0.55) [5,6]. Post-procedural ECG showed ST-segment resolution and new Q-waves in leads III and aVF with ischemic T-waves (Fig. 2). The patient had an uneventful in-hospital recovery and was discharged on post-operative day 4 on dual antiplatelet therapy, statin and beta-blocker.

Discussion

The LCx artery arising from the right sinus of Valsalva or from the right coronary artery RCA is one of the most

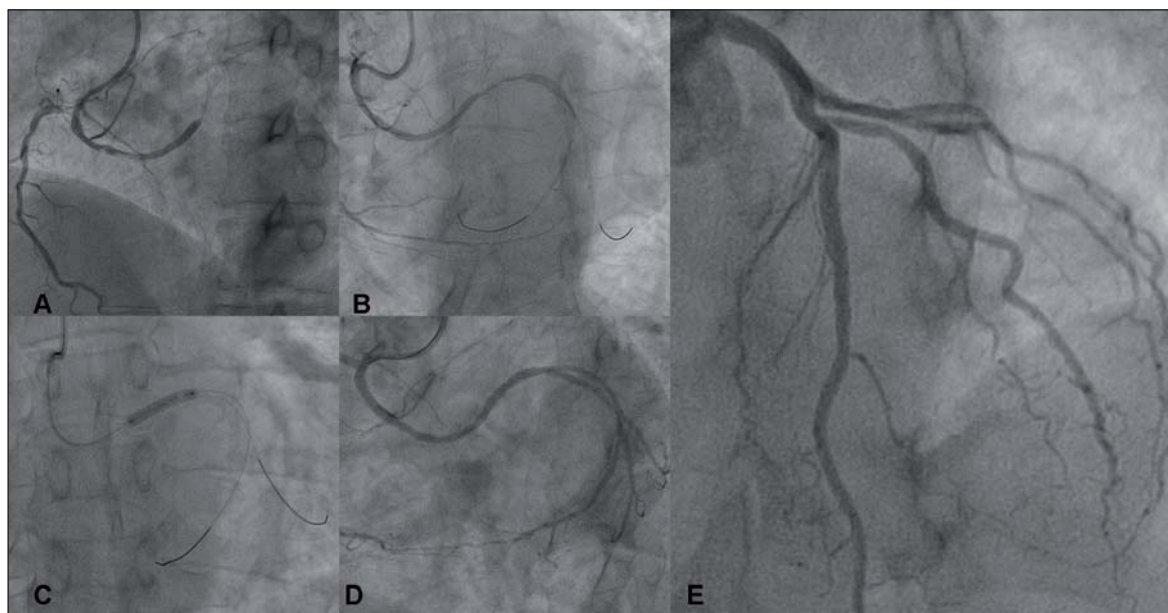

Fig. 1 – Interventional procedure on the anomalous left circumflex artery (LCx). (A) Baseline angiography showing the moderately diseased right coronary artery and the occluded anomalous arising LCx. (B) After wire recanalization and gentle balloon pre-dilatation at the site of occlusion, a residual stenosis can be observed proximally to the obtuse marginal and the posterior descending branches. (C) Stent implantation on the residual stenosis. (D) Final angiographic result after drug-eluting stent implantation on the anomalous LCx. (E) Baseline angiography of the left coronary artery.

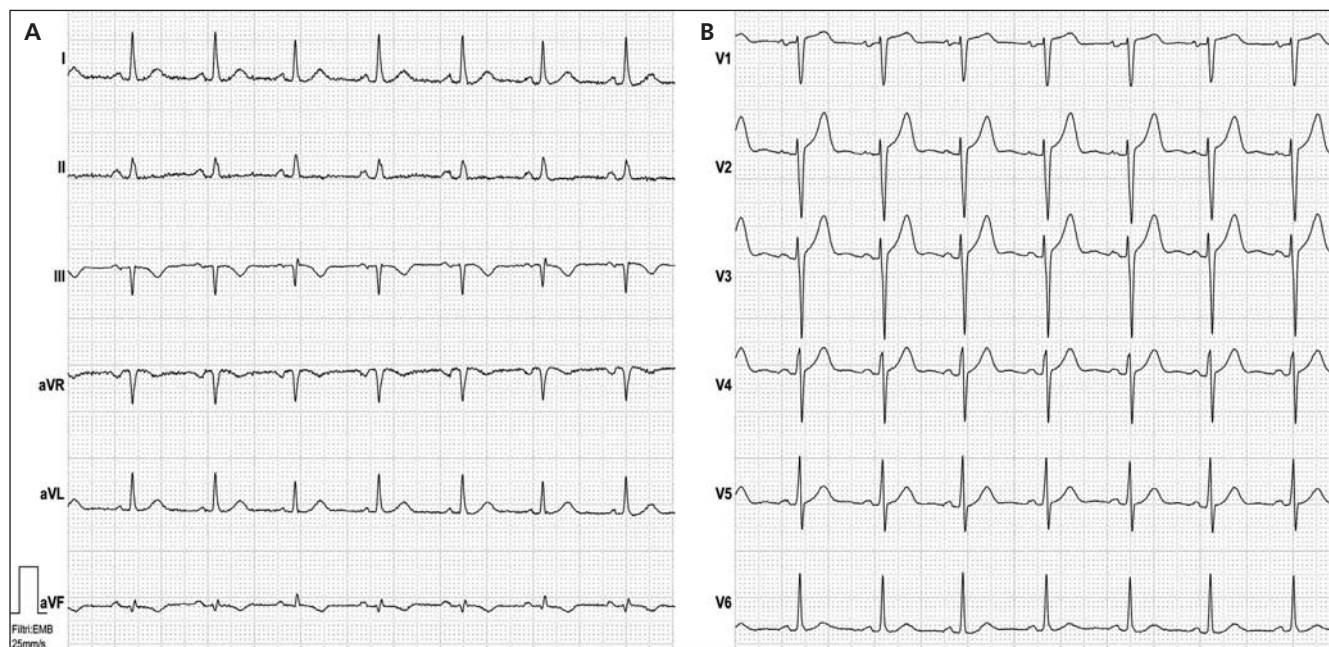

Fig. 2 – Electrocardiogram at hospital discharge showing new Q-waves with ischemic T-waves in leads III and aVF.

common coronary anomalies, occurring in 0.67% of the population [7]. The anomalous LCx usually pursues a posterior retro-aortic course, anterior to the left atrium, before supplying the postero-lateral surface of the left ventricle [8]. Previous studies have intriguingly shown that the anomalous circumflex artery arising from the RCA or, separately, from the right sinus of Valsalva is prone to an increased incidence of atherosclerotic lesions [9,10]. Failure to demonstrate this anomaly may lead to erroneous interpretations of coronary artery anatomy in the setting of emergency angiography for acute coronary syndrome. Indeed, the relative frequency of LCx with anomalous origin demands a high level of anticipation during the diagnostic study to assure that adequate visualization of coronary anatomy has been obtained and that the culprit lesion has been identified. To this purpose, fast pre-procedural echocardiographic assessment is crucial not only to estimate left ventricular ejection fraction [11], but especially to identify regional wall motion abnormalities which allow the operator to anticipate the location of the culprit lesion at angiography.

Technical difficulties may typically arise in PCI to anomalous coronary arteries, especially in the setting of STEMI. Major determinants of procedural success are angiographic knowledge of the course of the anomalous artery and the appropriate selection of guiding catheter and wires, which play a pivotal role in providing stability and coaxiality of the guiding catheter independently that the vascular access used [12]. The peculiarity of the presented case consists in the acute occlusion in an LCx originating from the right sinus of Valsalva in a patient with elusive ECG changes, which are typically encountered in patients with acute occlusion of the LCx. Indeed, the relative insensitivity of the conventional ECG to detect an acute coronary occlusion in the posterior circulation and its clinical ramifications can often result in a missed diagnosis [13].

Conclusion

Interventional cardiologists frequently encounter unusual cases, such as the one reported here, despite the overall low prevalence of anomalous coronary arteries. The knowledge of anatomy and the appropriate selection of suitable technical devices allow achieving successful results even in uncommon presentations and emergency situations.

Conflict of interest

None.

Funding body

None.

Ethical statement

Authors state that the research was conducted according to ethical standards.

Informed consent

The corresponding author declares, on behalf of all authors, that informed consent was obtained from the subject referred in this case report.

References

- [1] A. Kardos, L. Babai, L. Rudas, et al., Epidemiology of congenital coronary artery anomalies: a coronary arteriography study on a central European population, *Catheterization and Cardiovascular Diagnosis* 42 (1997) 270–275.
- [2] O. Topaz, E.J. DeMarchena, E. Perin, et al., Anomalous coronary arteries: angiographic findings in 80 patients, *International Journal of Cardiology* 34 (1992) 129–138.
- [3] O. Yamanaka, R.E. Hobbs, Coronary artery anomalies in 126,595 patients undergoing coronary arteriography, *Catheterization and Cardiovascular Diagnosis* 21 (1990) 28–40.
- [4] F. Versaci, A. Gaspardone, F. Tomai, et al., A comparison of coronary artery stenting with angioplasty for isolated stenosis

- of the proximal left anterior descending coronary artery: five-year clinical follow up, *Heart* 90 (2004) 672–675.
- [5] G. Andò, G. Morabito, C. de Gregorio, et al., The ACEF score as predictor of acute kidney injury in patients undergoing primary percutaneous coronary intervention, *International Journal of Cardiology* 168 (2013) 4386–4387.
- [6] O. Trio, C. de Gregorio, G. Andò, Myocardial dysfunction after subarachnoid haemorrhage and tako-tsubo cardiomyopathy: a differential diagnosis?, *Therapeutic Advances in Cardiovascular Disease* 4 (2010) 105–107.
- [7] H.L. Page Jr., H.J. Engel, W.B. Campbell, C.S. Thomas Jr., Anomalous origin of the left circumflex coronary artery. Recognition, angiographic demonstration and clinical significance, *Circulation* 50 (1974) 768–773.
- [8] P. Angelini, Coronary artery anomalies: an entity in search of an identity, *Circulation* 115 (2007) 1296–1305.
- [9] P. Samarendra, S. Kumari, M. Hafeez, et al., Anomalous circumflex coronary artery: benign or predisposed to selective atherosclerosis, *Angiology* 52 (2001) 521–526.
- [10] K.P. Morgan, G.M. Morris, Y. Al-Najjar, et al., Percutaneous intervention on anomalous circumflex coronary arteries – a single centre experience, *Cardiovascular Revascularization Medicine* 13 (2012) 335–340.
- [11] G. Ando, G. Morabito, C. de Gregorio, et al., Age, glomerular filtration rate, ejection fraction, and the AGEF score predict contrast-induced nephropathy in patients with acute myocardial infarction undergoing primary percutaneous coronary intervention, *Catheterization and Cardiovascular Interventions* 82 (2013) 878–885.
- [12] G. Andò, D. Capodanno, Radial versus femoral access in invasively managed patients with acute coronary syndrome: a systematic review and meta-analysis, *Annals of Internal Medicine* 163 (2015) 932–940.
- [13] A. Krishnaswamy, A.M. Lincoff, V. Menon, Magnitude and consequences of missing the acute infarct-related circumflex artery, *American Heart Journal* 158 (2009) 706–712.